Hematology Atlas



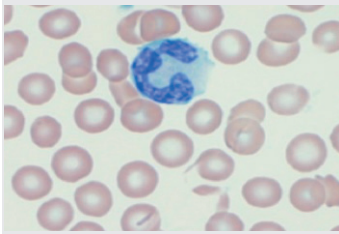

Canine Segmented (Mature) Neutrophil



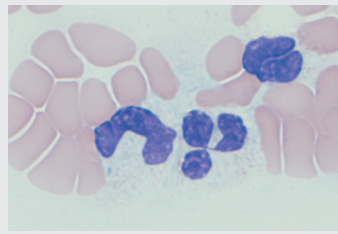

Canine Segmented (Mature) Neutrophils



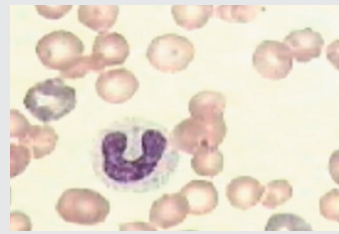

Canine Band Neutrophil



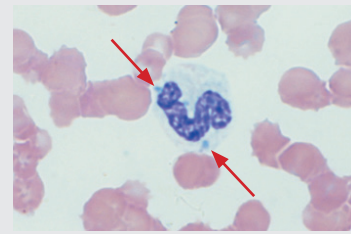

Canine Neutrophil with Döhle Bodies



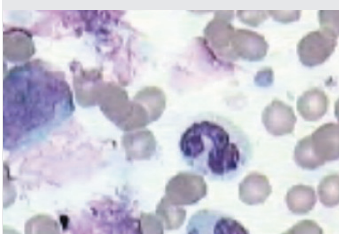

Feline Segmented (Mature) Neutrophil



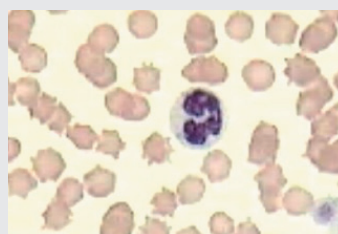

Feline Segmented (Mature) Neutrophil



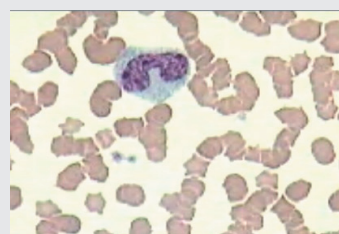

Feline Band Neutrophil



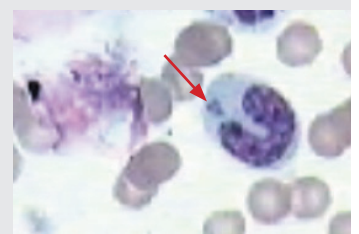

Feline Band Neutrophil with Döhle Body



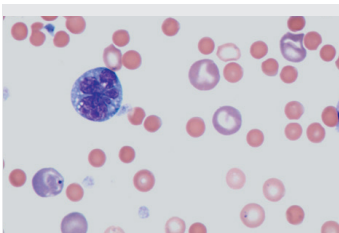

Canine Monocyte



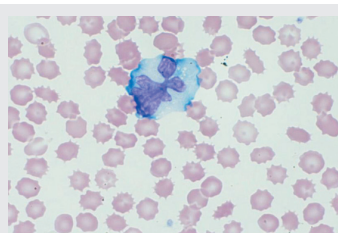

Canine Monocyte



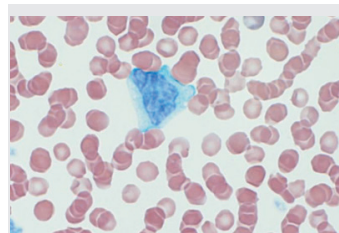

Feline Monocyte



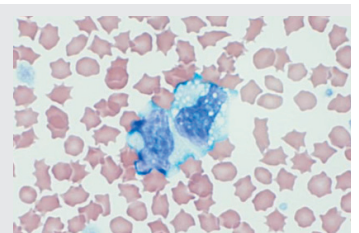

Feline Monocyte



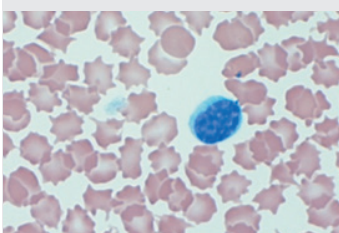

Canine Lymphocyte



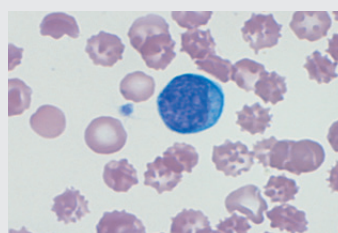

Canine Reactive Lymphocyte



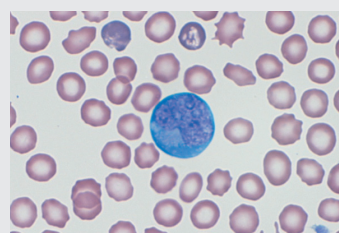

Canine Immunoblast



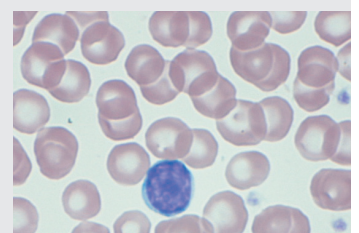

Canine Lymphocyte



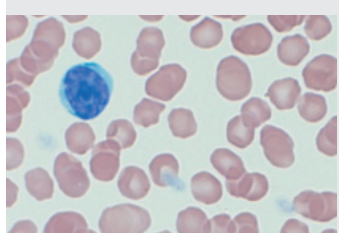

Feline Lymphocyte



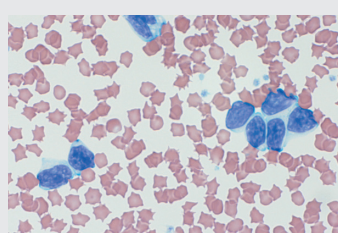

Feline Lymphocytes



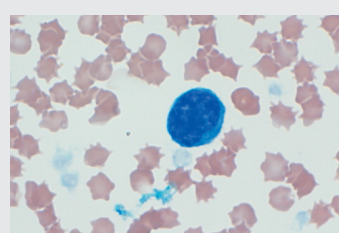

Feline Reactive Lymphocyte



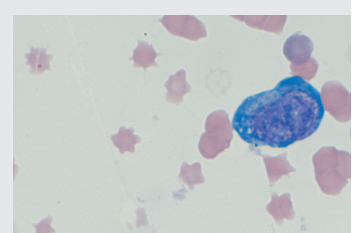

Feline Immunoblast



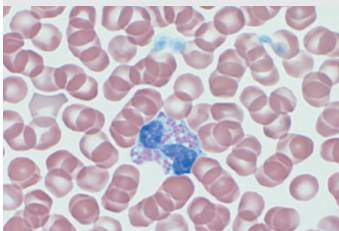

Canine Eosinophil



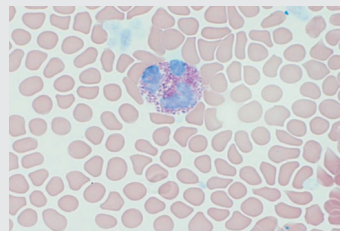

Feline Eosinophil



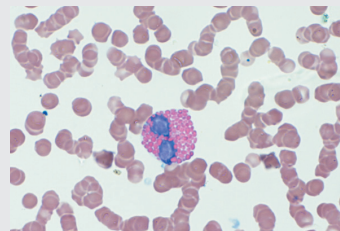

Equine Eosinophil



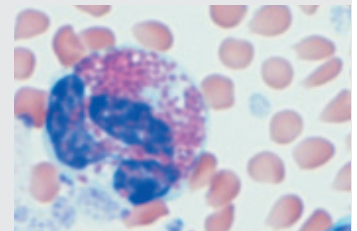

Caprine Eosinophil

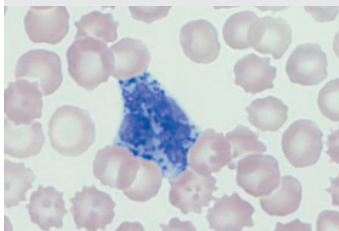

Canine Basophil

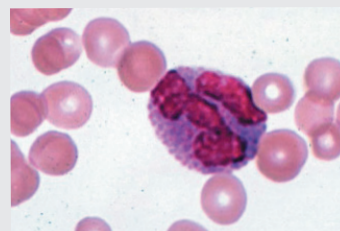

Feline Basophil

Pathologic Conditions



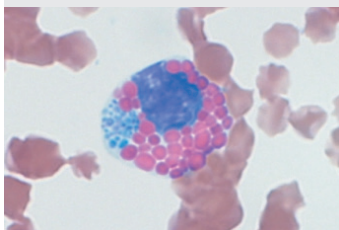

Equine eosinophil with Anaplasma phagocytophilum.



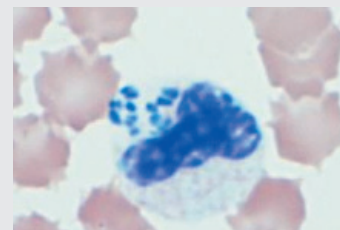

Canine neutrophil with Anaplasma phagocytophilum.



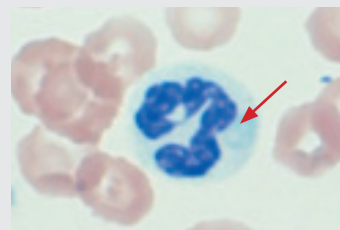

Canine distemper inclusion. Wright's stain. The inclusion stains pale blue.



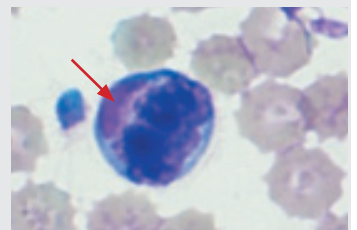

Canine distemper inclusion. Diff Quik stain. Inclusion stains pink.



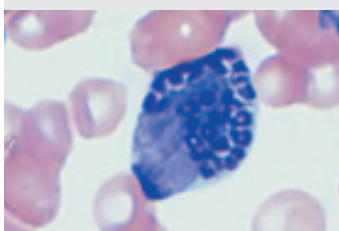

Canine blood, large granular lymphocytic leukemia. Granules are often surrounded by a vacuole.



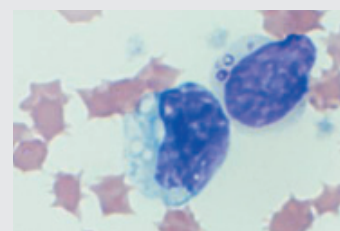

Canine blood, large granular lymphocytic leukemia. Degranulation leaves only vacuoles in some cells.



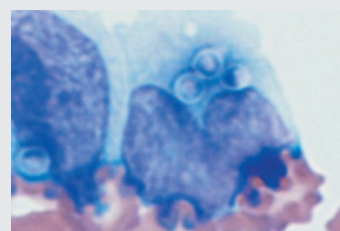

Canine monocytes with budding Histoplasma capsulatum.



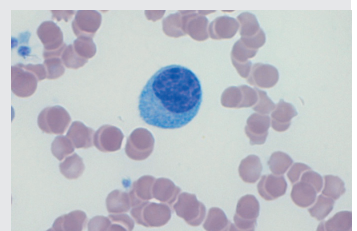

Feline plasma cell and RBC rouleaux. Plasma cell myeloma.



For further assistance, please call Heska's Technical Support Services at 800.464.3752, option 3.